# Reliability of CBCT in the diagnosis of dental asymmetry

Antônio Carlos de Oliveira Ruellas¹, Leonardo Koerich², Carolina Baratieri³, Claudia Trindade Mattos⁴, Matheus Alves Junior⁵, Daniel Brunetto⁵, Lindsey Eidson⁶

**Objective:** The aim of this study was to validate a method used to assess dental asymmetry, in relation to the skeletal midline, by means of CBCT. **Methods:** Ten patients who had CBCT scans taken were randomly selected for this study. Five different observers repeated 10 landmarks (x, y and z variables for each) and 12 linear measurements within 10 days. Measurements were taken in both arches to evaluate symmetry of first molars, canines and dental midline in relation to the skeletal midline. Intraclass correlation coefficient (ICC) was carried out to assess intra- and interobserver reliability for landmarks and distances. Average mean difference was also assessed to check measurement errors between observers. **Results:** ICC landmarks was  $\geq 0.9$  for 27 (90%) and 25 (83%) variables for intra- and interobserver, respectively. ICC for distances was  $\geq 0.9$  for 7 (58%) and 5 (42%), respectively. All ICC landmarks for distances were  $\geq 0.75$  for both intra- and interobserver. The mean difference between observers was  $\leq 0.6$  mm for all the distances. **Conclusion:** The method used to assess dental asymmetry by means of CBCT is valid. Measurements of molars, canines and dental midline symmetry with the skeletal midline are reproducible and reliable when taken by means of CBCT and by different operators.

Keywords: Cone-beam computed tomography. Imaging. Three-dimensional diagnosis. Dental arch.

Objetivo: validar um método para avaliar assimetria dentária, em relação à linha média esquelética, usando TCFC. Métodos: dez pacientes que realizaram TCFC foram selecionados aleatoriamente para esse estudo. Cinco diferentes observadores repetiram 10 pontos de referência (com variáveis x, y e z, para cada ponto) e 12 medidas lineares em um intervalo de 10 dias. As medições foram realizadas em ambas as arcadas, para avaliar a simetria de primeiros molares, caninos e linha média dentária, em relação à linha média esquelética. Índice de correlação intraclasse (ICC) foi realizado para verificar a confiabilidade intraobservador e interobservadores para os pontos de referência e distâncias. A diferença média também foi avaliada, para checar os erros de mensuração entre os observadores. Resultados: ICC para os pontos de referência foram ≥ 0,9 para 27 (90%) e 25 (83%) das variáveis para intra- e interobservadores respectivamente. ICC para distâncias foi ≥ 0,9 para 7 (58%) e 5 (42%), respectivamente. Todas as medidas de ICC para distâncias foram > 0,75 para intraobservador e interobservadores. A diferença média entre observadores foi ≤ 0,6mm para todas as distâncias. Conclusão: o método de verificação de assimetria dentária utilizando TCFC é válido. Medições de molares, caninos e linha média dentária com a linha média esquelética são reproduzíveis e confiáveis quando feitas utilizando TCFC, mesmo que por diferentes operadores.

Palavras-chave: Tomografia computadorizada de feixe cônico. Diagnóstico por imagem. Imagem tridimensional. Arcada dentária.

Submitted: September 15, 2012 - Revised and accepted: January 19, 2013

How to cite this article: Ruellas ACO, Koerich L, Baratieri C, Mattos CT, Alves Junior M, Brunetto D, Eidson L. Reliability of CBCT in the diagnosis of dental asymmetry. Dental Press J Orthod. 2014 Mar-Apr;19(2):90-5. doi: http://dx.doi.org/10.1590/2176-9451.19.2.090-095.oar

Contact address: Antônio Carlos de Oliveira Ruellas Rua Professor Rodolpho Paulo Rocco, 325 – Rio de Janeiro/RJ — Brazil. CEP: 21941-913 – E-mail: antonioruellas@yahoo.com.br

<sup>&</sup>lt;sup>1</sup>Phd in Dentistry and Adjunct Professor, Federal University of Rio de Janeiro (UFRJ).

<sup>&</sup>lt;sup>2</sup>MSc in Orthodontics, UFRJ.

<sup>&</sup>lt;sup>3</sup>Phd in Orthodontics, UFRJ.

<sup>&</sup>lt;sup>4</sup>Phd in Orthodontics, UFRJ. Adjunct Professor, UFF.

<sup>&</sup>lt;sup>5</sup>Doctorate student in Orthodontics, UFRJ.

<sup>&</sup>lt;sup>6</sup>MSc in Orthodontics, University of North Carolina.

<sup>»</sup> The authors report no commercial, proprietary or financial interest in the products or companies described in this article.

<sup>»</sup> Patients displayed in this article previously approved the use of their facial and intraoral photographs.

### INTRODUCTION

Patients with malocclusion often present one or more characteristics related to asymmetry, for instance, Class II or III subdivision, dental midlines that are not coincident with each other, and/or dental midlines that are not coincident with the facial midline. Proper orthodontic treatment planning requires a correct diagnosis. Dental arch rotation on the vertical axis, known as yaw, is often omitted in classifications and diagnosis. This important piece of information can determine the need for asymmetric mechanics or extractions to correct a dental midline shift or a unilateral Class II or III relationship, for example.

Different methods can be used for diagnosis of patient's dental symmetry in relation to the skeletal midline (midsagittal plane). Burstone<sup>1</sup> has suggested, within a few limitations, the use of posteroanterior radiography to evaluate maxillary and mandibular discrepancies and the upper and lower dental midlines in relation to the skeletal midline. Another method suggests that the median raphe is the patient's skeletal midline.3 In this method, the relationship between teeth and bone can be analyzed by means of dental casts. Furthermore, the methods described by Moyer3 or Proffit4 can help to identify asymmetry by means of a ruler and a bow divider or a symmetric grid, respectively. More recently, advances in technology have allowed the transfer of plaster models to a computer by using scanners.<sup>5</sup> They have also enabled three-dimensional models to be created on the basis of data obtained from Cone Beam Computed Tomography (CBCT), reproducing the patient's teeth and surrounding bone structures.6 These models, however, are not linked to the patient's face anatomy; therefore, the advantages that a CBCT can provide, such as skeletal and dental diagnosis, are not used to their full potential. With a view to addressing such issue, some computer programs allow navigation in CBCT data through tomographic slices taken in the three planes of space and, with adjustment of the threshold, it is possible to visualize, at the same time, the teeth, bone and soft tissues.<sup>7</sup> Thus, the aim of this study was to validate a method used to evaluate, by means of CBCT, dental asymmetry (molars, canine and dental midline) in relation to the skeletal midline.

# **MATERIAL AND METHODS**

Sample size calculation was carried out ( $\alpha = 0.05$ ;  $\beta = 0.2$ ;  $\rho_0 = 0.45$ ;  $\rho_1 = 0.90$ )<sup>8</sup> and revealed that ten patients would be enough for 10 observations (twice, 5 observers).

This study, approved by the Federal University of Rio de Janeiro Institutional Review Board, comprised ten patients who were being orthodontically treated and had CBCT taken. Patients were randomly selected. In selecting the sample, the following exclusion criteria were applied: absence of canines and incisors; presence of restorations at the evaluated sites; and syndromes, such as cleft lip and palate, by which maxillary bone formation could be affected.

The CBCT equipment used was an i-CAT (Imaging Sciences, Hatfield, PA), with a 13 x 17 cm field of view, voxel dimension of 0.4 mm and exposure time of 20 seconds. The images were obtained at 120 kVp and 5 mA. All patients were in maximum intercuspation during the scan.

After the images were taken, one operator imported all DICOM (Digital Images and Communication in Medicine) files into Dolphin 3D (Dolphin Imaging, version 11.0, Chatsworth, CA) software. For standardization purposes, the Frankfort Horizontal Plane was horizontally oriented for all patients. In addition, slice thickness was set to be equal to the voxel size. Patients' data were saved and all the observers started taking the measurements at this point. Each observer had to orient the patient's head (turning to left or right, only) and had to try to match the skeletal midline with the sagittal plane (Fig 1),

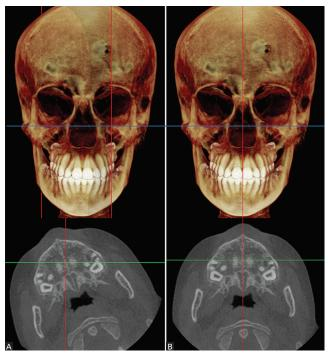

**Figure 1** - **A**) Example of a patient with the Frankfort Horizontal Plane horizontally oriented. **B**) After one operator reoriented the skeletal midline with the sagittal plane (red).

using nasion, anterior nasal spine and posterior nasal spine as reference, before beginning the analyses.

Five different observers — all students of Orthodontics, with one to two years of experience working with CBCT — were asked to test the reproducibility of 10 landmarks and 12 distances using the CBCT scans, as shown in Tables 1 and 2. Calibration was done

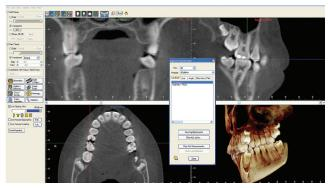

Figure 2 - Example of landmark positioning. After being identified in three different slices, the landmark was plotted in the axial view of the multiplanar reconstruction (lower left box).

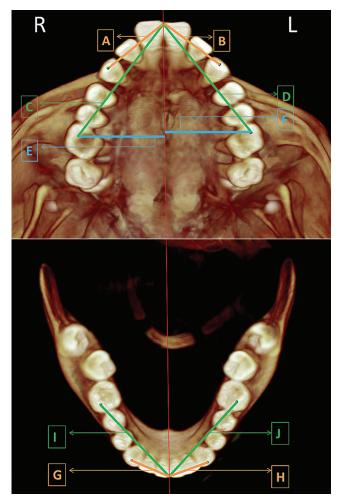

Figure 3 - Linear distances as shown in Table 2.

with two scans that were not included in the sample. Evaluations were carried out independently and repeated within an interval of ten days. For more accuracy in the following step, the size of the landmarks was set at 0.01 mm. All four views (sagittal, axial, coronal and the rendered image) were used as reference to locate the landmarks. However, landmarks were only plotted in the axial slices of the multiplanar reconstruction (Fig 2). Figure 3 and 4 show the distances between the landmarks used in the study.

Landmarks and distances were obtained by means of the Digitize/Measurement tool available in the 3D view of the software. After all landmarks were plotted, the next step was to measure the distance between them. The software did not allow automatic connection between two landmarks. For this reason, this step had to be taken manually. To calculate the distance between two landmarks, the observer only connected the landmarks of interest. Both landmarks and distances were exported to Microsoft Excel (Microsoft Corporation, Redmond, WA).

## STATISTICAL ANALYSES

Analyses were carried out with the Statistical Package for the Social Sciences 17.0 (Chicago, IL, USA). Intra-examiner and inter-examiner reliability values for both landmarks and distances were determined by using intraclass correlation coefficients (ICCs).

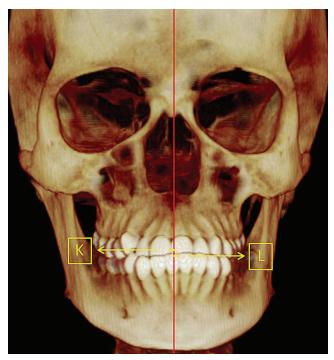

Figure 4 - Linear distances as shown in Table 2.

Table 1 - Localization of the landmarks used in the study.

Landmark	Anatomic region	Coronal slice	Axial slice	Sagittal slice	
Maxilla					
UR6	Right molar mesiobuccal cusp tip	Middle-inferior-most point	Middle point	Middle-inferior-most point	
UR3	Right canine cusp tip	Middle-inferior-most point	Middle point	Middle-inferior-most point	
UML	Skeletal midline at upper incisors incisal edge	Middle-inferior-most point between incisors	Middle point between incisors	Anterior-inferior-most point	
UL6	Left molar mesiobuccal cusp tip	Middle-inferior-most point	Middle point	Middle-inferior-most point	
UL3	Left canine cusp tip	Middle-inferior-most point	Middle point	Middle-inferior-most point	
		Mandible			
LR6	Right molar mesiobuccal cusp tip	Middle-superior-most point	Middle point	Middle-superior-most point	
LR3	Right canine cusp tip	Middle-superior-most point	Middle point	Middle-superior-most point	
LML	Skeletal midline at lower incisors incisal edge	Middle-superior-most point between incisors	Middle point between incisors	Anterior-superior-most point	
LL6	Left molar mesiobuccal cusp tip	Middle-superior-most point	Middle point	Middle-superior-most point	
LL3	Left canine cusp tip	Middle-superior-most point	Middle point	Middle-superior-most point	

Table 2 - Distance between landmarks

	Maxilla			
Distance A	Distance between UR3 and UML			
Distance B	Distance between UL3 and UML			
Distance C	Distance between UR6 and UML			
Distance D	Distance between UL6 and UML			
Distance E	Distance between UR6 90° to the skeletal midline			
Distance F	Distance between UL6 90° to the skeletal midline			
Mandible				
Distance G	Distance between LR3 and LML			
Distance H	Distance between LL3 and LML			
Distance I	Distance between LR6 and LML			
Distance J	Distance between LL6 and LML			
Midline				
Distance K	Distance between the skeletal midline and the midline of the upper teeth			
Distance L	Distance between the skeletal midline and the midline of the lower teeth			

Average mean differences for the distances measured by different examiners (measurement errors) were summarized, and descriptive statistics were applied. The paired t-test was also applied to detect significant mean differences. The level of significance was set at 0.05.

#### **RESULTS**

The reliability in defining the landmarks was estimated by ICC for each coordinate of each landmark. As a result, 30 variables (x, y and z for each landmark) were tested. The ICC was  $\geq 0.9$  for 27 (90%) of all intraobserver assessments, and the lowest intraobserver coefficient was 0.706. The ICC was  $\geq 0.9$  for 25 (83%) for all interobserver assessments, and the lowest interobserver coefficient was 0.591.

Table 3 shows the frequency of intraobserver and interobserver reliability estimated by ICC for the distances measured.

Table 4 shows the frequency of the mean difference for the distances measured by each observer. The mean difference was calculated using paired t-tests performed between every two observers for each distance. The results are summarized in Table 4 and illustrate that 10 (83%) measurements had a very small mean difference of less than 0.5 mm and no measurement had a mean difference greater than 1 mm.

Table 5 lists the reliability estimated by ICC and the interobserver mean difference for each distance.

#### DISCUSSION

Only skeletal structures were used to define the skeletal midline in this study. The references used were

**Table 3** - Frequency of intra and interobserver reliability estimated by intraclass correlation coefficient (ICC) for the distances measured.

Values	Intraobserver		Interobserver	
values		(%)		(%)
ICC ≥ 0.90	7	58	5	42
0.75 < ICC < 0.90	5	42	4	33
0.45 < ICC ≤ 0.75	0	0	3	25
ICC ≤ 0.45	0	0	0	0
Total	12	100	12	100

**Table 4** - Frequency of the mean difference among observers on the distances measured.

Values (mm)	n	(%)
≥ 2	0	0
1 < x < 2	0	0
0.5 < x ≤ 1	2	17
≤ 0.5	10	83
Total	12	100

**Table 5** - Reliability estimated by intraclass correlation coefficient (ICC) for each distance.

Distances	Intraobserver reliability	Interobserver reliability	Interobserver mean difference (mm)
А	0.932	0.920	0.31
В	0.883	0.859	0.34
С	0.959	0.934	0.35
D	0.969	0.900	0.54
Е	0.886	0.916	0.60
F	0.949	0.867	0.41
G	0.813	0.862	0.23
Н	0.917	0.741	0.26
I	0.893	0.866	0.50
J	0.963	0.946	0.22
К	0.781	0.591	0.35
L	0.958	0.740	0.38

landmarks such as anterior and posterior nasal spine and nasion. Differently from other studies using CBCT, 9,10 only the Frankfort Horizontal Plane was pre-oriented and each individual observer later established the skeletal midline. The reason was that if the head was already oriented with the skeletal midline in the sagittal plane, it would increase the likelihood for bias and make it easier for each observer to define the plane.

Head orientation does not influence linear measurements;<sup>11</sup> as long as the same landmarks were obtained, measurements should be the same.

Grauer et al<sup>7</sup> demonstrated that landmarks are better located when plotted in the stack of slices rather than in rendered images. This technique was employed by our study of which results corroborate the findings of other researches that showed high values for intraclass<sup>9,10</sup> and interclass<sup>9,12</sup> correlation for landmarks identified in dental structures.

Creed et al<sup>6</sup> showed that anteroposterior measurements for molars can be reliably taken using either digital models or surface models made on the basis of CBCT data. Asquith et al<sup>13</sup> investigated dental casts and 3D digital study models and found that intraexaminer mean differences for this variable were  $\leq 0.05$  mm and  $\leq 0.32$  mm, respectively. Our study had slightly higher mean differences; however, it was interexaminer instead of intraexaminer. In addition, the values were not clinically significant (all of them  $\leq 0.54$  mm). The present research also confirmed that the same type of anteroposterior evaluation can be applied for the canines.

Mean difference between observers for distances from skeletal to dental midlines were ≤ 0.4 mm. The other transversal measurement, molars perpendicular line to the skeletal midline, showed good reliability between observers. Other techniques have been applied for this evaluation. However, conventional or 3D digital models can use only the palatal rugae as reference, which is reliable for growing patients.<sup>14</sup> Nonetheless, using the raphe as the skeletal midline may not be the best option, as it has different shapes and curvatures.1 Nevertheless, skeletal midline and raphe have been associated in the past. 15 With 3D surface models, one can obtain other structures that would likely provide a reliable skeletal midline. However, the production of these models involves either hiring a specialized company, which implies in higher costs,6 or computer expertise, which is extremely time consuming. 9,16 To our view, the process involved in any of these options does not outweigh the benefits.

The advantages of the proposed method are as follows: the possibility of assessing and reproducing patients' skeletal midline and relating it to the teeth and soft tissues, and the possibility of directly taking measurements in the CBCT slices by means of simple techniques. Based on recent controversies, the main disadvantage is that not every patient needs a CBCT scan. Additionally, even though it

is an important piece of data that can be obtained for cases of skeletal asymmetry, we do not recommend that CBCT scans be taken for this purpose only. In spite of being recommended for very specific cases, CBCT scans have lower radiation doses, <sup>17,18</sup> lower costs and good accuracy. <sup>19</sup> For this reason, the exam has been increasingly used, in addition to becoming more accepted. <sup>20</sup> The radiation doses involved in this type of exam are similar to those of a full-mouth series of radiographs. Furthermore, one single CBCT scan is able to provide data for airway, sinus and TMJ analyses. <sup>21,22</sup> On the other hand, another drawback is the potential presence of artifacts in the areas of interest and the need for specific software for evaluation.

Clinically determining dental midline shifts using the soft tissue as reference can be misleading when there are asymmetries in nose, chin or philtrum.<sup>23</sup> The proposed "imaginary plumb" method<sup>24</sup> as a true vertical line is affected by the patient and operator position as well as the parallax effect.

Anteroposterior dental asymmetry is often present in subdivision malocclusions. It can be corrected by means of minor dental movements or extractions depending on the degree of the discrepancy. It is necessary to diagnose in which arch and side the asymmetry is located to decide which mechanics will be applied. The evaluation on dental casts will use the raphe as the skeletal midline, but some degree of variation might occur between different operators due to the shape of the raphe. Therefore, evaluating dental asymmetry by means of CBCT images and having the skeletal midline as reference provides useful information for diagnosis.

#### CONCLUSION

Measurements for molars, canines and incisors in relation to the skeletal midline taken to assess dental asymmetry are reproducible and reliable when taken by means of CBCT.

### REFERENCES

- Burstone CJ. Diagnosis and treatment planning of patients with asymmetries. Semin Orthod. 1998;4(3):153-64.
- Ackerman JL, Proffit WR, Sarver DM, Ackerman MB, Kean MR. Pitch, roll, and yaw: describing the spatial orientation of dentofacial traits. Am J Orthod Dentofacial Orthop. 2007;131(3):305-10.
- Moyers RE. Handbook of orthodontics. Chicago: Year Book Medical Publishers; 1988.
- Proffit WR, Fields HW, Sarver DM. Contemporary orthodontics. St. Louis: Mosby: 2007.
- Boldt F, Weinzierl C, Hertrich K, Hirschfelder U. Comparison of the spatial landmark scatter of various 3D digitalization methods. J Orofac Orthop. 2009;70:247-63.
- Creed B, Kau CH, English JD, Xia JJ, Lee RP. A comparison of the accuracy of linear measurements obtained from cone beam computerized tomography images and digital models. Semin Orthod. 2011;17:40-56
- Grauer D, Cevidanes LS, Proffit WR. Working with DICOM craniofacial images. Am J Orthod Dentofacial Orthop. 2009:136(3):460-70.
- 8. Walter SD, Eliasziw M, Donner A. Sample size and optimal designs for reliability studies. Stat Med. 1998;17(1):101-10.
- Oliveira AE, Cevidanes LH, Phillips C, Motta A, Burke B, Tyndall D.
   Observer reliability of three-dimensional cephalometric landmark identification on cone-beam computerized tomography. Oral Surg Oral Med Oral Pathol Oral Radiol Endod. 2009;107(2):256-65.
- Sanders DA, Rigali PH, Neace WP, Uribe F, Nanda R. Skeletal and dental asymmetries in Class II subdivision malocclusions using conebeam computed tomography. Am J Orthod Dentofacial Orthop. 2010;138(5):542.e1-20; discussion 542-3.
- El-Beialy AR, Fayed MS, El-Bialy AM, Mostafa YA. Accuracy and reliability of cone-beam computed tomography measurements: influence of head orientation. Am J Orthod Dentofacial Orthop. 2011;140(2):157-65.
- Fuyamada M, Nawa H, Shibata M, Yoshida K, Kise Y, Katsumata A, et al. Reproducibility of landmark identification in the jaw and teeth on 3-dimensional cone-beam computed tomography images. Angle Orthod. 2011;81(5):843-9.

- 13. Asquith J, Gillgrass T, Mossey P. Three-dimensional imaging of orthodontic models: a pilot study. Eur J Orthod. 2007;29(5):517-22.
- Almeida MA, Phillips C, Kula K, Tulloch C. Stability of the palatal rugae as landmarks for analysis of dental casts. Angle Orthod. 1995;65(1):43-8.
- Harvold EP, Trugue M, Viloria JO. Estabilishing the median plane in posteroanterior cephalograms. In: Salzmann JA, editor. Roentgenographic cephalometrics. Philadelphia: J. B. Lippincott; 1961.
- Cevidanes LH, Oliveira AE, Grauer D, Styner M, Proffit WR. Clinical application of 3D imaging for assessment of treatment outcomes. Semin Orthod. 2011;17:72-80.
- Ludlow JB, Davies-Ludlow LE, Brooks SL. Dosimetry of two extraoral direct digital imaging devices: NewTom cone beam CT and Orthophos Plus DS panoramic unit. Dentomaxillofac Radiol. 2003;32:229-34.
- Schulze D, Heiland M, Thurmann H, Adam G. Radiation exposure during midfacial imaging using 4- and 16-slice computed tomography, cone beam computed tomography systems and conventional radiography. Dentomaxillofac Radiol. 2004;33(2):83-6.
- Mozzo P, Procacci C, Tacconi A, Martini PT, Andreis IA. A new volumetric CT machine for dental imaging based on the cone-beam technique: preliminary results. Eur Radiol. 1998;8(9):1558-64.
- Kapila S, Conley RS, Harrell WE Jr. The current status of cone beam computed tomography imaging in orthodontics. Dentomaxillofac Radiol. 2011;40(1):24-34.
- Cha JY, Mah J, Sinclair P. Incidental findings in the maxillofacial area with 3-dimensional cone-beam imaging. Am J Orthod Dentofacial Orthop. 2007;132(1):7-14.
- Mah JK, Danforth RA, Bumann A, Hatcher D. Radiation absorbed in maxillofacial imaging with a new dental computed tomography device. Oral Surg Oral Med Oral Pathol Oral Radiol Endod. 2003;96(4):508-13.
- 23. Beyer JW, Lindauer SJ. Evaluation of dental midline position. Semin Orthod. 1998;4(3):146-52.
- Jerrold L, Lowenstein LJ. The midline: diagnosis and treatment. Am J Orthod Dentofacial Orthop. 1990;97(6):453-62.